RESEARCH ARTICLE

Management of abdominal tuberculosis in a community-based hospital in a highincome developing country

Hussam Mousa¹, Saleh Abdel-Kader¹ and Fikri M. Abu-Zidan^{2*}

Abstract

Background: The delayed diagnosis and management of abdominal tuberculosis increases its mortality. We aimed to study the clinical presentation, management, and outcome of patients who had abdominal tuberculosis and were treated at Al-Ain Hospital, Al-Ain City, United Arab Emirates.

Methods: All patients who had abdominal tuberculosis and were treated at Al-Ain Hospital between January 2011 and December 2018 were studied. Data were collected retrospectively using a structured protocol including demography, clinical presentation, diagnostic methods, management, and outcome.

Results: Twenty-four patients having a median age of 30 years were studied with an incidence of 0.6/100,000 population. The most common symptoms were abdominal pain (95.8%) and malaise (79.2%). Fever was present only in nine patients (37.5%). Laboratory investigations, except for polymerase chain reaction immunoassay, were not helpful. Chest X-ray was abnormal in three patients (12.5%). Ultrasound and abdominal CT scan were non-specific. Thirteen patients needed surgical intervention for diagnosis or therapy. Diagnosis was confirmed by histopathology in 15 patients (62.5%), immunological assays in 7 patients (29.2%), microbiological culture in 1 patient (4%), and therapeutic trial in 1 patient (4%). The most common type of abdominal tuberculosis was gastrointestinal in 13 patients (54.2%) followed by free wet peritonitis in 5 patients (20.8%). All patients had quadruple anti-tuberculous therapy for a minimum of 6 months. The median hospital stay was 6.5 days. None of our patients died.

Conclusions: Diagnosis of abdominal tuberculosis remains challenging despite advances in medical technology and diagnostic tools. The limited need for diagnostic therapy in our study supports the benefit of PCR assay. Surgery was mainly indicated as the last option to reach the diagnosis or to treat complications.

Keywords: Tuberculosis, Extrapulmonary, Abdominal, Diagnosis, Surgery, Management

* Correspondence: fabuzidan@uaeu.ac.ae

²Department of Surgery, College of Medicine and Health Sciences, UAE University, Al-Ain, UAE

Full list of author information is available at the end of the article







[©] The Author(s). 2021 **Open Access** This article is licensed under a Creative Commons Attribution 4.0 International License, which permits use, sharing, adaptation, distribution and reproduction in any medium or format, as long as you give appropriate credit to the original author(s) and the source, provide a link to the Creative Commons licence, and indicate if changes were made. The images or other third party material in this article are included in the article's Creative Commons licence, unless indicated otherwise in a credit line to the material. If material is not included in the article's Creative Commons licence and your intended use is not permitted by statutory regulation or exceeds the permitted use, you will need to obtain permission directly from the copyright holder. To view a copy of this licence, visit http://creativecommons.org/licenses/by/4.0/. The Creative Commons Public Domain Dedication waiver (http://creativecommons.org/publicdomain/zero/1.0/) applies to the data made available in this article, unless otherwise stated in a credit line to the data.

Introduction

Tuberculosis is one of the 10 leading causes of death globally, being responsible for the highest mortality caused by a single bacterium. Latent tuberculosis occurs in about one quarter of the world population. In 2019, 10 million people had tuberculosis of whom 1.2 million died [1, 2]. Extrapulmonary tuberculosis accounts for 20% of tuberculosis [3]. Abdominal tuberculosis is the second most common type after pulmonary tuberculosis and accounts for 10–15% of all extrapulmonary cases [4, 5].

It is a misconception that abdominal tuberculosis is a disease of poor communities because it may occur in developed countries, especially in immunocompromised patients [5]. This disease can be transmitted to the gastrointestinal tract by swallowing the infected sputum to the lymph nodes and solid organs by lymphatic and hematogenous spread; and to the internal organs, such as the fallopian tubes and adnexa in females, from adjacent infected foci [6-8]. Abdominal tuberculosis is a great mimicker for many diseases, such as malignancy and Crohn's disease, and this may present a major challenge for diagnosis if it is not suspected [7-9]. Delayed diagnosis and treatment increase mortality by about 10% [10]. We aimed to study the clinical presentation, diagnosis, management, and outcome of patients who had abdominal tuberculosis and were treated at Al-Ain Hospital, Al-Ain City, United Arab Emirates.

Patients and methods

Ethics approval and consent to participate

Ethical approval was given by Al-Ain Hospital Research Ethics Committee, Al-Ain, UAE, (Ethical approval number: AAHEC-04-20-009). Patients' informed consent was not required as the study was retrospective. Personal patient identifiers were protected during data collection.

Study setting and population

Al-Ain Hospital was the main acute care surgery center in Al-Ain City, having 550 beds until March 2021 when it was designated the COVID-19 care hospital of the city during the COVID-19 pandemic. The population of Al-Ain City was estimated to be around half a million during the study period [11].

Inclusion criteria

All patients who had abdominal tuberculosis and were treated at Al-Ain Hospital between January 2011 and December 2018 were included.

Data collection

Data were collected retrospectively. A special protocol was developed, tested, and refined before collecting the data. Data were collected by an experienced surgeon (S A-K) who was instructed and trained by the senior

author (FAZ) to assure the accuracy of data collection. Collected data included demographics (age, gender, nationality), clinical presentation, diagnostic methods, type of abdominal tuberculosis, management, and clinical outcome.

Statistical analysis

Data were presented using summary descriptive statistics including median (range) for continuous or ordinal data and number (%) for categorical data. Missing data were not imputed, and percentages were calculated from available data. Incidence was calculated by dividing the annual number of cases by the city population during the study period and was expressed as cases per 100,000 inhabitants. We used the Statistical Package for the Social Sciences (IBM-SPSS version 26, Chicago, IL) for statistical analysis.

Results

History and clinical findings

Twenty-four patients having a median (range) age of 30 (19–59) years were studied. Thirteen (54.3%) were females (Table 1). The incidence of abdominal tuberculosis was 0.6 per 100,000 population. The most common presenting symptoms were abdominal pain (95.8%), malaise (79.2%), and loss of appetite (79.2%). Fever was present in only nine patients (37.5%). The median duration of symptoms prior to seeking medical care was 2 months. Five patients had a comorbidity or previous disease (20.8%): one had previous lung tuberculosis, one had lung tuberculosis and diabetes, one had lung tuberculosis and colonic adenocarcinoma, one had a desmoid tumor of abdominal wall, and one was hypertensive with chronic renal disease. HIV test was done in 14 patients and was negative in all. The most common clinical

 Table 1 Demography of 24 patients with abdominal

tuberculosis treated at Al-Ain Hospital during the period January 2011 to December 2018

Variable	Value
Gender	
Female	13 (54.2%)
Male	11 (45.8%)
Age	30 (19–59)
Nationality	
Philippines	6 (25%)
Ethiopia	5 (20.8%)
India	5 (20.8%)
Bangladesh	3 (12.5%)
Oman	2 (8.3%)
Other	3 (12.5%)

Data are presented as median (range) or number (%) as appropriate

Table 2 Symptoms and signs of 24 patients with abdominaltuberculosis treated at Al-Ain Hospital during the period January2011 to December 2018

Variable	Number (%)
Symptoms	
Abdominal pain	23 (95.8)
Malaise	19 (79.2)
Loss of appetite	19 (79.2)
Nausea	16 (66.7)
Loss of weight	15 (62.5)
Diarrhea	13 (54.2)
Fever	9 (37.5)
Night sweats	6 (25)
Vomiting	5 (20.8%)
Signs	
Tenderness	18 (75)
Abdominal distension	9 (37.5)
Guarding	8 (33.3)
Ascites	8 (33.3)
Rigidity	2 (8.3)
Negative bowel sounds	2 (8.3)

findings were abdominal tenderness (75%) and distension (37.5%) (Table 2). Only two patients presented with a clear picture of peritonitis (8.3%). The most common type of abdominal tuberculosis was gastrointestinal (54.2%) followed by free wet peritonitis (ascites) (20.8%) (Table 3). Abdominal tuberculosis was suspected in only 13 patients (54.2%) on admission (Table 4).

Laboratory investigations

C-reactive protein (CRP) was raised in 16 patients (80%), leukocytosis was present in 3 patients (13.63%), and thrombocytosis in 8/22 patients (36.3%) (Table 5). Immunoassay was performed in 14 patients and was diagnostic in 7 of them.

Table 4 Suspected diagnosis of 24 patients with provenabdominal tuberculosis treated at Al-Ain Hospital during theperiod January 2011 to December 2018

Suspected diagnosis	Number (%)
Abdominal tuberculosis	13 (54.2)
Acute appendicitis	4 (16.7)
Abdominal mass	3 (12.5)
Intestinal obstruction	1 (4.2)
Peritonitis	1 (4.2)
Biliary colic	1 (4.2)
Abdominal wall abscess	1 (4.2)

Radiological workup

Chest X-ray was abnormal in only three patients (12.5%). Two had pleural effusion while the third had left apical pleural scarring. Ultrasound was done in 14 patients and showed abnormal non-specific findings in 11. These findings included free intraperitoneal fluid in 4 patients, intraperitoneal soft tissue masses in three patients, intraperitoneal lymph nodes in three patients, thickened bowel in two patients, thickened omentum in two patients, encysted ascites in one patient (Fig. 1), and abdominal wall mass in one patient. Abdominal CT scan was done in 16 patients. Abdominal tuberculosis was suggested only in three patients: one had an omental cake and adenopathy, the second had a mass suggestive of necrotic tuberculous adenopathy (Fig. 2), and the third had a thickened bowel with suspected pulmonary tuberculosis. Other findings from abdominal CT were non-specific, and included lymphadenopathy in four patients, ileocecal mass in three patients, thickened bowel in three patients, free intraperitoneal fluid in two patients, abdominal cocoon in one patient, thickened omentum in one patient, and iliopsoas abscess in one patient (Fig. 3).

Colonoscopy

Colonoscopy was performed in 6 patients having ileocecal pathologies. Four had ulcers and two had masses. Biopsies were taken in all 6 patients and were diagnostic in only 2.

Table 3 Type of abdominal tuberculosis in 24 patients treated at Al-Ain Hospital during the period January 2011 to December 2018 and their diagnostic workup

Workup	Gastrointestinal N = 13	Wet peritonitis N = 5	Dry peritonitis N = 4	Lymphadenopathy N = 2	Total <i>n</i> = 24 Number (%)
Immunoassay	9	3	1	1	14 (58.3%)
Ultrasound	7	4	2	1	14 (58.3%)
CT Scan	7	5	2	2	16 (66.7%)
Colonoscopy	6	0	0	0	6 (25%)
Laparoscopy	2	2	1	0	5 (20.8%)
Laparotomy	3	0	2	1	6 (25%)

Table 5 Blood investigations of 24 patients with abdominaltuberculosis treated at Al-Ain Hospital during the period January2011 to December 2018

Blood investigations	Value	
CRP (normal value < 5 mg/l)	25.1 (2–239)	
≥ 5 mg/l	16/20 (80%)	
White blood cell count (normal value 4.5–11 \times 10 ⁹ /l)	6.65 (3.6–13.7)	
> 11 × 10 ⁹ /l	3/22 (13.6%)	
ESR (0-20/h)	27 (12–68)	
> 20/h	4/8 (50%)	
Hemoglobin (normal value 12.1–20 g/dl)	11.7 (7–16.5)	
< 12.1 g/dl	12 (50%)	
Lymphocytes (normal value 1000–3.500/µl)	1700 (130–2800)	
< 1000 µL	3/22 (13.6%)	
Platelets (normal value 140–400 \times 1000/ml)	338 (156–711)	
> 400 × 1000/ml	8/22 (36.3%)	

Data are presented as median, range or number (%) as appropriate. Percentages are calculated from available data

Surgical management

Thirteen patients had surgery. Five had laparoscopy, one had an elective cholecystectomy and biopsy, one had a diagnostic biopsy, three were converted to open surgery of whom two had right open hemicolectomy, while the third had cocoon abdomen which was released. Six patients had laparotomy as the initial procedure. Two needed only a biopsy, two had small bowel resection anastomosis, and two had right hemicolectomy. Two patients had abdominal wall surgery: one had an incision and drainage of an abscess, and one had an excision of a mass. Table 3 shows the summary of the diagnostic workup of the different types of abdominal tuberculosis in our study.

Final diagnosis

Diagnosis was confirmed by histopathology showing caseating granuloma in 15 patients (62.5%). Two of these patients had acid-fast bacilli on the slides. Immunological assays were diagnostic in 7 patients (29.2%). One patient grew mycobacterium tuberculosis (4%). The workup of one patient was non-conclusive and a therapeutic trial was used to confirm the diagnosis (4%).

Outcome

Three patients had postoperative complications (12.5%): one patient had wound infection, another had pleural effusion, and a third had a sinus formation. All patients had quadruple anti-tuberculous therapy which included Isoniazid, Rifampin, Ethambutol, and Pyrazinamide for a minimum of 6 months. The patients stayed in the hospital for a median range of 6.5 (0–21) days and were followed up for a period of 6–12 months. One patient

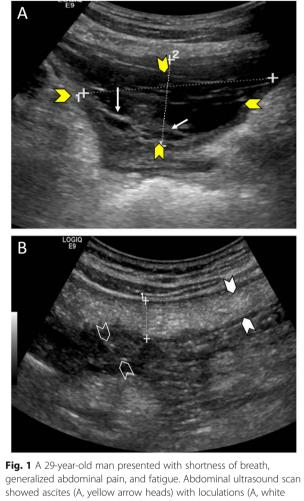

generalized abdominal pain, and fatigue. Abdominal ultrasound scan showed ascites (A, yellow arrow heads) with loculations (A, white arrows) in the pelvis and the left iliac fossa. The peritoneum (B, white arrow heads) and omentum (B, empty arrow heads) were thickened. Peritoneal and pleural fluid cytology were suggestive of an inflammatory tuberculous process. The patient responded to the anti-tuberculous therapy

needed readmission complaining of vomiting which resolved. None of our patients died.

Discussion

Our study has shown that the clinical diagnosis of abdominal tuberculosis remains challenging despite advances in medical technology and diagnostic tools. Our patient group was mainly adults in their thirties with equal male to female distribution; abdominal tuberculosis was suspected in only half of our patients: this is similar to other studies [5, 12]. The incidence of abdominal tuberculosis was 0.6 per 100,000 population. The majority of our cases were low-income expatriate workers. Peritonitis, which is a late manifestation of the disease [7–10], occurred in less than 10% of our patients. The speedy development of a well-funded health care

system in the United Arab Emirates (UAE) and the diversity of its population make it an ideal setting for studying abdominal tuberculosis. The UAE has a population of 10 million including more than 200 nationalities [13] as shown in Table 1.

was positive

Tuberculosis remains a challenging global disease. This paper serves as a reminder for acute care surgeons about the difficulties which may be encountered in its management. Acute care surgeons may find their patients in difficult situations of severe sepsis associated with unresolved bowel obstruction or peritonitis that cannot be explained by the non-specific biochemical and radiological findings. Aiming to help these patients, they may perform emergency laparoscopy or laparotomy only to be surprised by the unfamiliar and unexpected operative findings of abdominal tuberculosis. This can be easily missed as malignancy even by experienced surgeons who are unfamiliar with this disease, which delays the diagnosis of tuberculosis and increases its mortality [10].

Fever was present in less than 40% while leukocytosis was present in less than 15% of our patients. If intraabdominal pus is found by aspiration or surgery in a healthy-looking patient who does not have fever and leukocytosis, abdominal tuberculosis should be suspected.

The laboratory and radiological workups were not very useful. Anemia and inflammatory markers, although alarming, are not specific [10]. Nevertheless, polymerase chain reaction (PCR) immunoassay tests suggested the diagnosis in seven patients (29.2%). Chest-X-ray was normal in most of our patients. Only 15-25% of abdominal tuberculosis patients have associated pulmonary tuberculosis [14]. Similarly, sonographic findings are nonspecific although they may show ascites, lymphadenopathy, and focal organ lesions [15]. Abdominal CT Scan is more accurate than ultrasound and may indicate the need for further diagnostic measures such as percutaneous aspiration or direct biopsy [15, 16]. It is useful in defining the type and the extent of abdominal tuberculosis [14, 17, 18]. CT scan findings include ascites, peritoneal thickening, lymph node enlargement, bowel wall thickening, and mesenteric fat stranding. These are difficult to differentiate from lymphomas, peritoneal carcinomatosis, and inflammatory bowel diseases [19, 20].

Fine needle aspiration cytology may demonstrate granulomatous cells necessitating the start of early medical therapy which will avoid laparoscopy or laparotomy [12]. In our study, the diagnosis was established histologically in 15 cases (62.5%). The decision to use

Fig. 2 A 29-year-old woman presented with epigastric and lower abdominal pain, fresh vaginal bleeding, and weight loss. Coronal CT scan of the abdomen with intravenous contrast revealed a nonenhanced complex mass lesion measures 4×2.5 cm anterior and to the right of the IVC at the level of L3-L4 vertebrae suggesting matted lymph nodes (arrows). Acid Fast Bacilli smear from the mass

right-sided back pain for 1-month duration. She was afebrile, had no cough or night sweats but was anemic. Abdominal CT scan with intravenous contrast showed an inflammatory mass in the right iliac fossa (yellow arrow heads) with sinus tracts communicating to a right iliopsoas abscess (white arrow heads). The patient was from an endemic area of tuberculosis and was treated with anti-tuberculous drugs

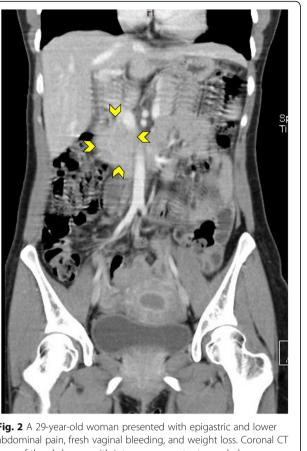

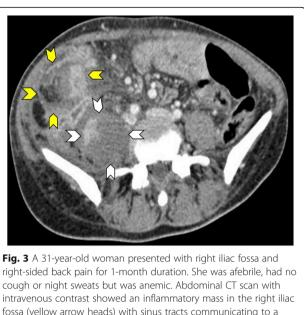

laparoscopy or laparotomy as a diagnostic method depends on the laparoscopic experience of the surgeon and the type of abdominal tuberculosis. Diagnostic laparoscopy is useful in obtaining tissue samples [21] especially in ascitic peritonitis. Open surgery is indicated in cases of tuberculous abdominal cocoon in order to peel off the fibrous tissue encasing the bowel and hence avoid bowel injury: this procedure was done in one of our patients [22].

Therapeutic diagnosis has a role where there is a high index of suspicion of abdominal tuberculosis and a negative workup [9]. This is especially important when abdominal tuberculosis cannot be differentiated from Crohn's disease [6]. Treating abdominal tuberculosis with steroids on the assumption that it is Crohn's disease is very risky and may lead to death [4, 10]. Therapeutic diagnosis was used in around 25% (16-29%) of abdominal tuberculosis in old studies [23-26]. We used this approach only in one patient (4%) which indicates improvements in the diagnostic accuracy. The new immunoassay tests suggested the diagnosis in 7 patients (29.2%). It is possible that 8/24 (33%) would have needed a therapeutic trial if the PCR immunoassay tests had not been available. Accurate PCR results, as reported by advanced tuberculosis research laboratories, cannot be assumed to be reproduced by community-based hospitals. Sampling errors, technical errors, or contamination of the samples in community-based hospitals may give false results [27]. Our results are very encouraging and possibly can be reproduced by other general hospitals. Although PCR is useful in supporting the clinical diagnosis, it cannot differentiate between dead and living mycobacterium because it gives positive results for a long time after the death of the bacteria. Accordingly, PCR should not be used for follow-up [27, 28].

In principle, abdominal tuberculosis should be treated medically, and surgery should be performed only when indicated, which is usually as the last option to reach a diagnosis or to treat complications. Globally, 20–40% of abdominal tuberculosis cases present acutely and need emergency surgery. Indications for surgery include bowel obstruction, perforation, and bleeding [5, 7, 10]. In our study 13 out of 24 patients (54.2%) needed surgery. The median duration of hospital stay in our study was 6.5 days which is less than that reported by others [5]. Despite the presence of comorbidities and associated disease in one fifth of our patients, none of them died, possibly because they were relatively young. The UAE has generally a young working population with very low mortality of severe sepsis at less than 1% [29].

Limitations

We must acknowledge that our study has certain limitations. *First*, the sample size is relatively small. Nevertheless, it represents all patients treated over 8 years in a major referral hospital for treating tuberculosis with a catchment population of half million inhabitants. *Second*, the study is retrospective in nature which carries the risk of missing data. *Finally*, we could not locate the source of infection which is important for infection control. The majority were expatriate workers suggesting that the infection was carried from overseas although we cannot be sure about that.

Conclusions

Diagnosis of abdominal tuberculosis remains challenging despite advancements in medical technology and diagnostic tools. The low percentage of the need for diagnostic therapy in our study supports the benefit of PCR assay. Surgery was mainly indicated as the last option to reach the diagnosis or to treat complications.

Abbreviations

CT: Computed tomography; ESR: Erythrocyte sedimentation rate; PCR: Polymerase chain reaction; UAE: United Arab Emirates

Acknowledgements

The authors thank Ms. Geraldine Kershaw, Lecturer, Medical Communication and Study Skills, Department of Medical Education, College of Medicine and Health Sciences, UAE University, for her professional linguistic and grammar corrections.

Authors' contributions

Conceived and designed the experiments: HM and FAZ. Retrieved and coded the data: HM, SA-K. Analyzed the data: FAZ. Wrote the paper: HM and FAZ. Critically read the paper: HM, SA-K, and FAZ. Approved the final version: HM, SA-K, FAZ. All authors read and approved the final manuscript.

Funding

None.

Availability of data and materials

Data will be available to the Editor on request.

Declarations

Ethics approval and consent to participate

Ethical approval has been given by Al-Ain Hospital Research Ethics Committee, Al-Ain, UAE, (Ethical approval number: AAHEC-04-20-009). Patients' informed consent was not required as the study was retrospective. Personal patients' identifiers were protected during data collection.

Consent for publication

Not applicable

Competing interests

The authors declare that they have no competing interests.

Author details

¹Al-Ain Hospital, Al-Ain, UAE. ²Department of Surgery, College of Medicine and Health Sciences, UAE University, Al-Ain, UAE.

Received: 10 February 2021 Accepted: 18 May 2021 Published online: 26 May 2021

References

 World Health Organization. Global tuberculosis report 2020. Geneva: World Health Organization; 2020. https://www.who.int/publications/i/item/978924 0013131. Accessed 25 Jan 2021

- Houben RM, Dodd PJ. The global burden of latent tuberculosis infection: a re-estimation using mathematical modelling. PLoS Med. 2016;13(10): e1002152. https://doi.org/10.1371/journal.pmed.1002152.
- Yang Z, Kong Y, Wilson F, Foxman B, Fowler AH, Marrs CF, et al. Identification of risk factors for extrapulmonary tuberculosis. Clin Infect Dis. 2004;38(2):199–205. https://doi.org/10.1086/380644.
- Rathi P, Gambhire P. Abdominal tuberculosis. J Assoc Physicians India. 2016; 64(2):38–47.
- Chalya PL, Mchembe MD, Mshana SE, Rambau PF, Jaka H, Mabula JB. Clinicopathological profile and surgical treatment of abdominal tuberculosis: a single centre experience in northwestern Tanzania. BMC Infect Dis. 2013;13(1):270. https://doi.org/10.1186/1471-2334-13-270.
- Abu-Zidan FM, Sheek-Hussein M. Diagnosis of abdominal tuberculosis: lessons learned over 30 years: pectoral assay. World J Emerg Surg. 2019; 14(1):33. https://doi.org/10.1186/s13017-019-0252-3.
- Pattanayak S, Behuria S. Is abdominal tuberculosis a surgical problem? Ann R Coll Surg Engl. 2015;97(6):414–9. https://doi.org/10.1308/rcsann.2015.0010.
- Alhajri K, Alzerwi N, Alsaleh K, Yousef HB, Alzaben M. Disseminated (miliary) abdominal tuberculosis after laparoscopic gastric bypass surgery. BMJ Case Rep. 2011;2011:bcr1220103591. https://doi.org/10.1136/bcr.12.2010.3591.5.
- Khan R, Abid S, Jafri W, Abbas Z, Hameed K, Ahmad Z. Diagnostic dilemma of abdominal tuberculosis in non-HIV patients: an ongoing challenge for physicians. World J Gastroenterol. 2006;12(39):6371–5. https://doi.org/10.374 8/wjg.v12.i39.6371.
- Weledji EP, Pokam BT. Abdominal tuberculosis: Is there a role for surgery? World J Gastrointest Surg. 2017;9(8):174–81. https://doi.org/1 0.4240/wjgs.v9.i8.174.
- Macrotrends. Al-Ain, UAE Metro Area Population 1950-2021. Available on: https://www.macrotrends.net/cities/22634/al-ain/population. Accessed 25 Jan 2021.
- Rana S, Farooqui MR, Rana S, Anees A, Ahmad Z, Jairajpuri ZS. The role of laboratory investigations in evaluating abdominal tuberculosis. J Family Community Med. 2015;22(3):152–7. https://doi.org/10.4103/2230-8229.163029.
- The United Arab Emirates' Government portal. Fact sheet. https://u.ae/en/a bout-the-uae/fact-sheet#:~:text=The%20UAE%20is%20a%20constitutiona l,the%20capital%20of%20the%20UAE&text=Recognised%20as%20a%2 0tolerant%20country,learning%20and%20touring%20the%20UAE. Accessed 26 Jan 2021.
- Debi U, Ravisankar V, Prasad KK, Sinha SK, Sharma AK. Abdominal tuberculosis of the gastrointestinal tract: revisited. World J Gastroenterol. 2014;20(40):14831–40. https://doi.org/10.3748/wjg.v20.i40.14831.
- Sheikh M, Abu-Zidan F, Al-Hilaly M, Behbehani A. Abdominal tuberculosis: comparison of sonography and computed tomography. J Clin Ultrasound. 1995;23(7):413–7. https://doi.org/10.1002/jcu.1870230704.
- Akhan O, Pringot J. Imaging of abdominal tuberculosis. Eur Radiol. 2002; 12(2):312–23. https://doi.org/10.1007/s003300100994.
- Abu-Zidan F, Al-Hilaly M, Mohtasib S, Denath F, Diab S. Role of CT Scan in the diagnosis of abdominal tuberculosis. In: Montorsi M, Zennaro F, editors. Proceedings of the second world week of professional updating in surgery and oncological disciplines of the University of Milan. General Surgery, vol. VII. Bologna, Italy: Monduzzi Editore; 1990. p. 35–40.
- Suri S, Gupta S, Suri R. Computed tomography in abdominal tuberculosis. Br J Radiol. 1999;72(853):92–8. https://doi.org/10.1259/bjr.72.853.10341698.
- Tirumani SH, Ojili V, Gunabushanam G, Shanbhogue AK, Nagar A, Fasih N, et al. Imaging of tuberculosis of the abdominal viscera: beyond the intestines. J Clin Imaging Sci. 2013;3(1):17. https://doi.org/10.4103/2156-7514.111234.
- da Rocha EL, Pedrassa BC, Bormann RL, Kierszenbaum ML, Torres LR, D'Ippolito G. Abdominal tuberculosis: a radiological review with emphasis on computed tomography and magnetic resonance imaging findings. Radiol Bras. 2015;48:181–91. https://doi.org/10.1590/0100-3984.2013.1801.
- Rai S, Thomas WM. Diagnosis of abdominal tuberculosis: the importance of laparoscopy. J R Soc Med. 2003;96(12):586–8. https://doi.org/10.1177/0141 07680309601204.
- 22. Wani I, Ommid M, Waheed A, Asif M. Tuberculous abdominal cocoon: original article. Ulus Travma Acil Cerrahi Derg. 2010;16(6):508–10.
- Abu-Zidan F, Al-Hilaly M, Diab S. Abdominal tuberculosis in Kuwait. In: Montorsi M, Zennaro F, editors. Proceedings of the Second World Week of Professional Updating in Surgery and Oncological Disciplines of the University of Milan. General Surgery, vol. VII. Bologna, Italy: Monduzzi Editore; 1990. p. 41–6.

- Shah S, Thomas V, Mathan M, Chacko A, Chandy G, Ramakrishna BS, et al. Colonoscopic study of 50 patients with colonic tuberculosis. Gut. 1992;33(3): 347–51. https://doi.org/10.1136/gut.33.3.347.
- Singh V, Kumar P, Kamal J, Prakash V, Vaiphei K, Singh K. Clinicocolonoscopic profile of colonic tuberculosis. Am J Gastroenterol. 1996;91(3):565–8.
- Uygur-Bayramicli O, Dabak G, Dabak R. A clinical dilemma: abdominal tuberculosis. World J Gastroenterol. 2003;9(5):1098–101. https://doi.org/10.3 748/wjg.v9.i5.1098.
- American Thoracic Society. Diagnostic standards and classification of tuberculosis in adults and children. Am J Respir Crit Care Med. 2000;161: 1376–95 PubMed PMID: 10764337.
- Mehta PK, Raj A, Singh N, Khuller GK. Diagnosis of extrapulmonary tuberculosis by PCR. FEMS Immunol Med Microbiol. 2012;66(1):20–36. https://doi.org/10.1111/j.1574-695X.2012.00987.x.
- Abdel-Kader S, Sartelli M, Abu-Zidan FM. Complicated intra-abdominal infections: a prospective validation study of the WSES Sepsis Severity Score. Singapore Med J. 2019;60(6):317–21. https://doi.org/10.11622/smedj.2018120.

Publisher's Note

Springer Nature remains neutral with regard to jurisdictional claims in published maps and institutional affiliations.

Ready to submit your research? Choose BMC and benefit from:

- fast, convenient online submission
- thorough peer review by experienced researchers in your field
- rapid publication on acceptance
- support for research data, including large and complex data types
- gold Open Access which fosters wider collaboration and increased citations
- maximum visibility for your research: over 100M website views per year

At BMC, research is always in progress.

Learn more biomedcentral.com/submissions

